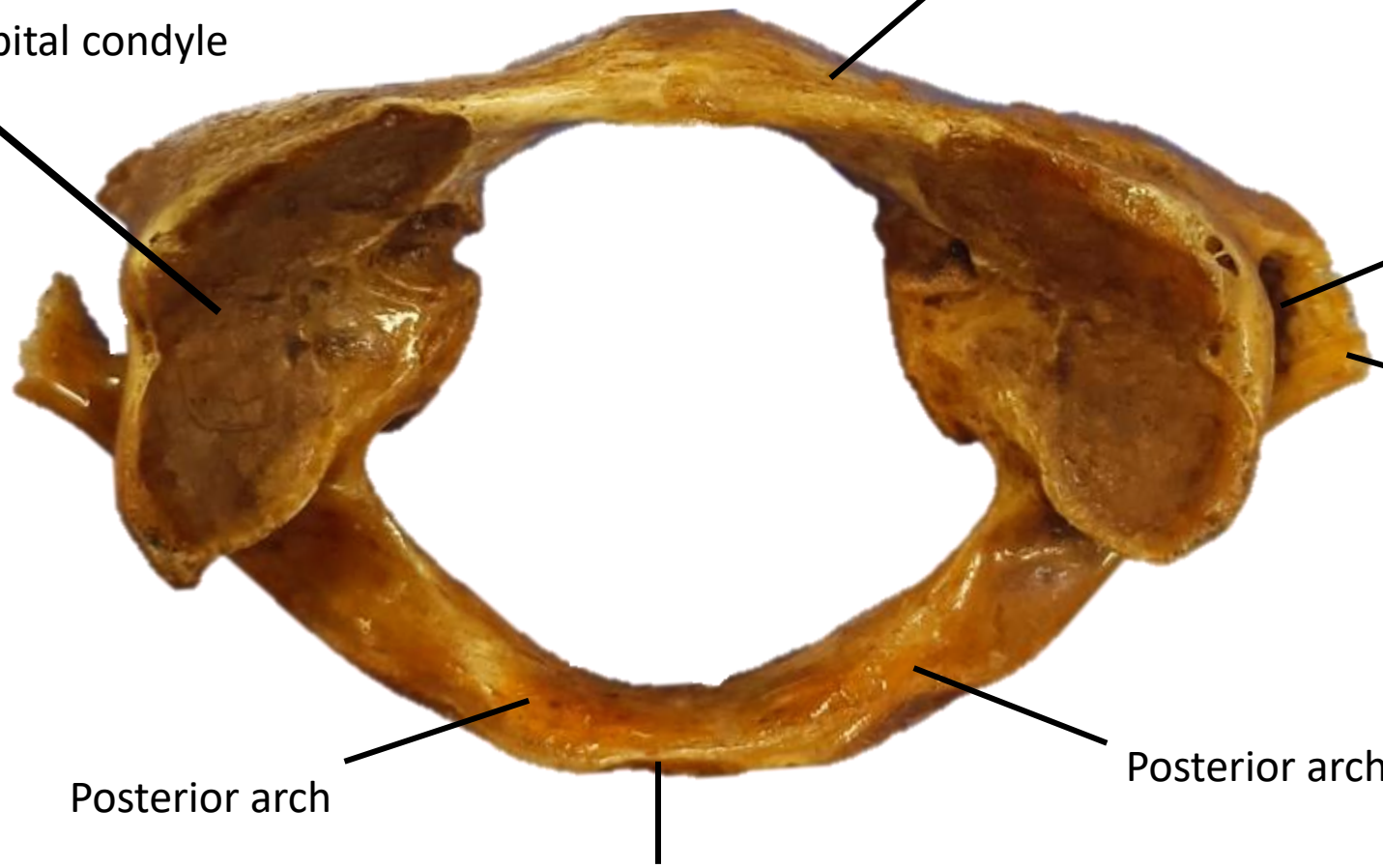


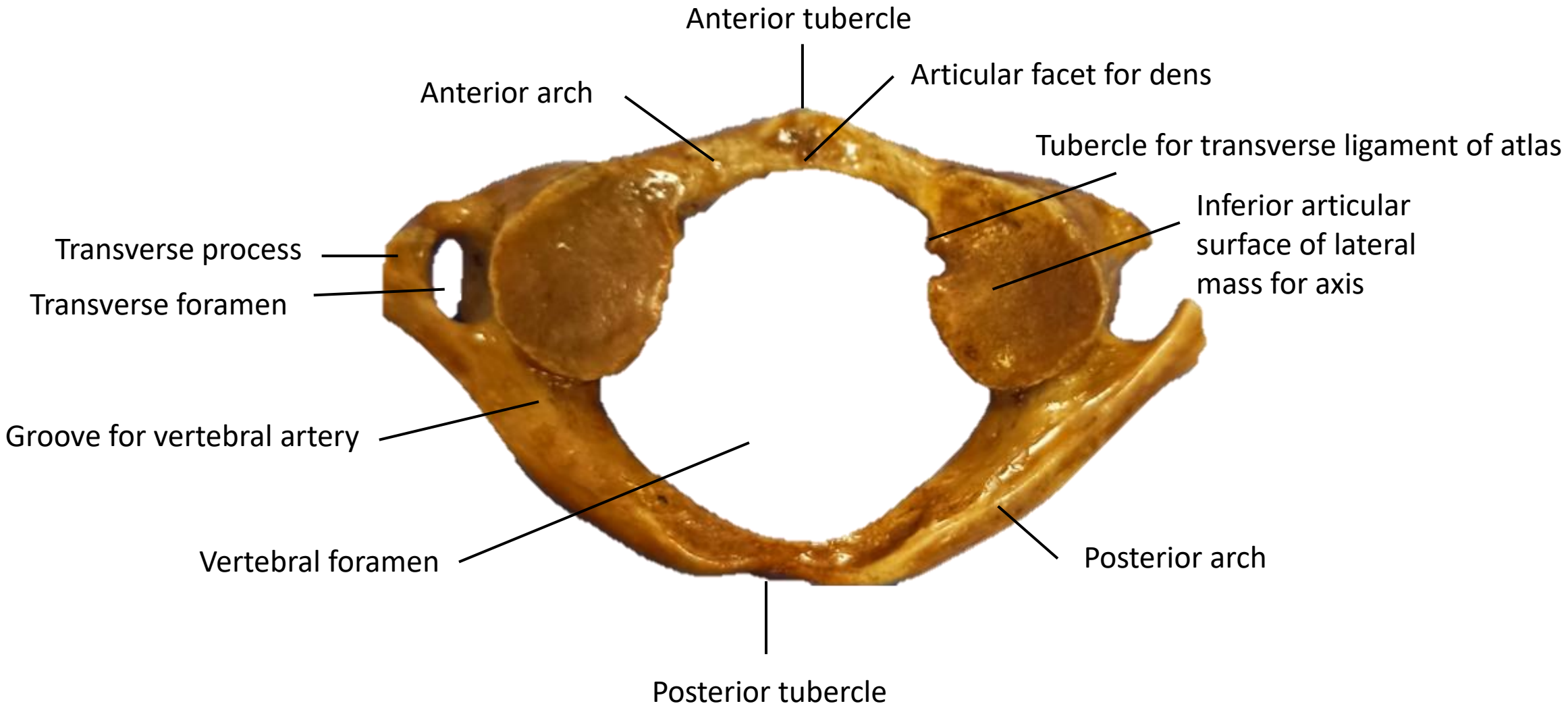
Fourth session of practical anatomy

- **Neck vertebrae**
- Neck muscles
- Neck trigonometry

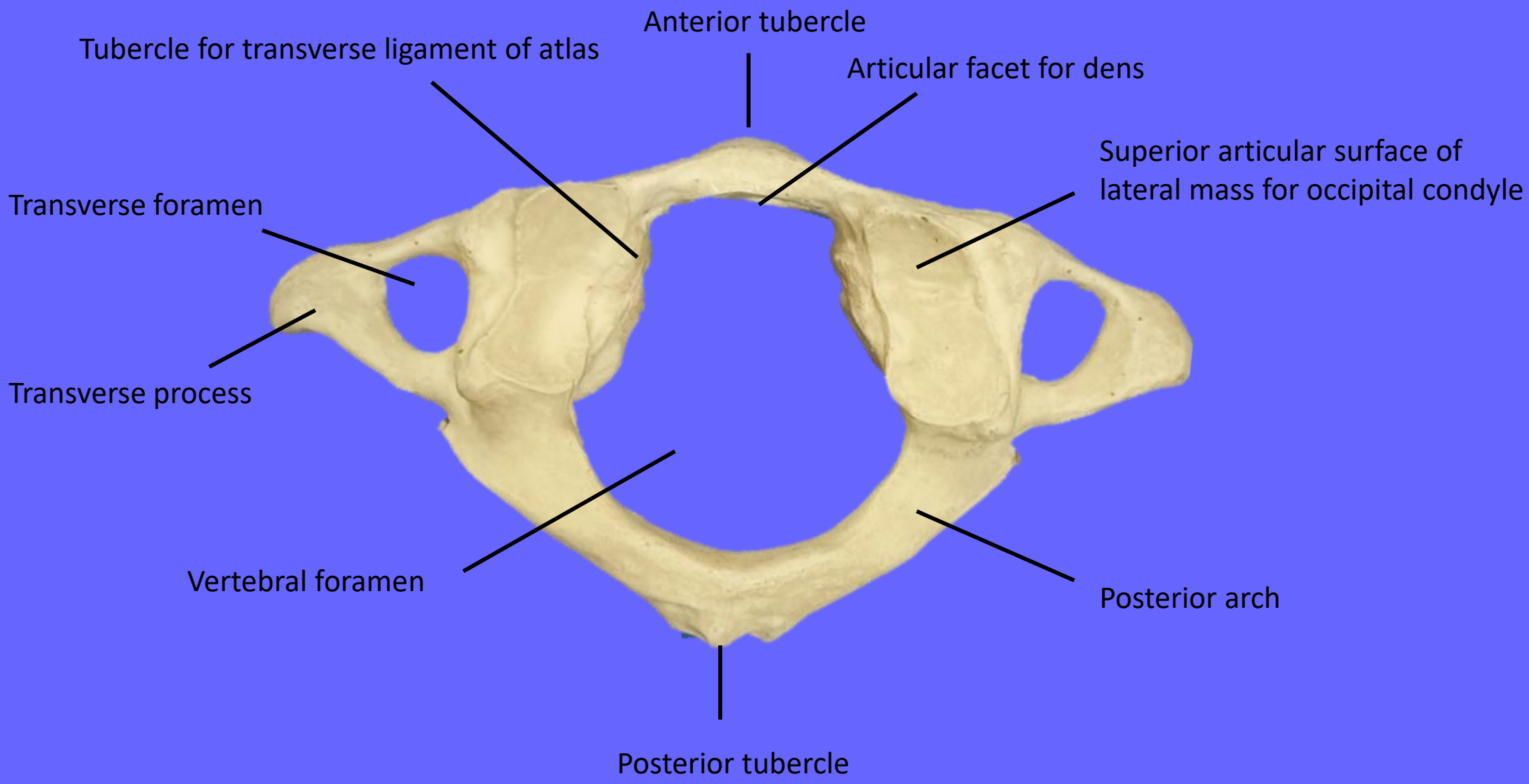
C1 superior view



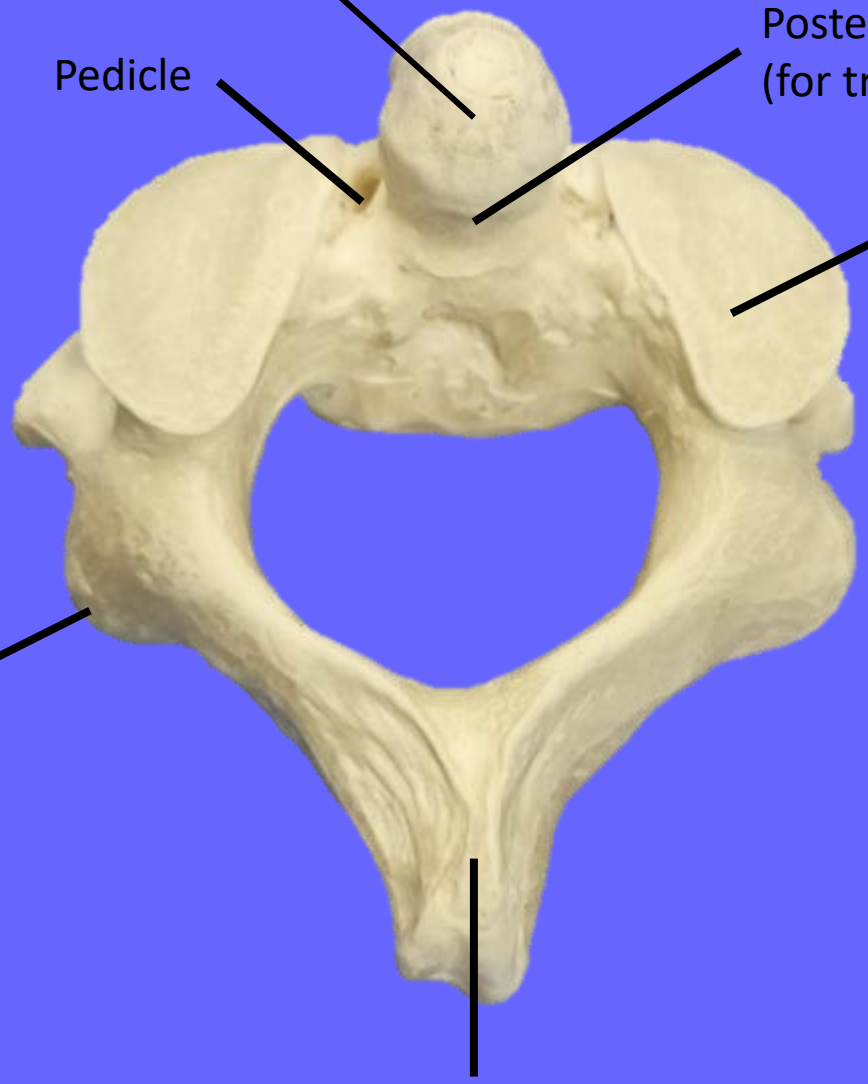
C1 inferior view



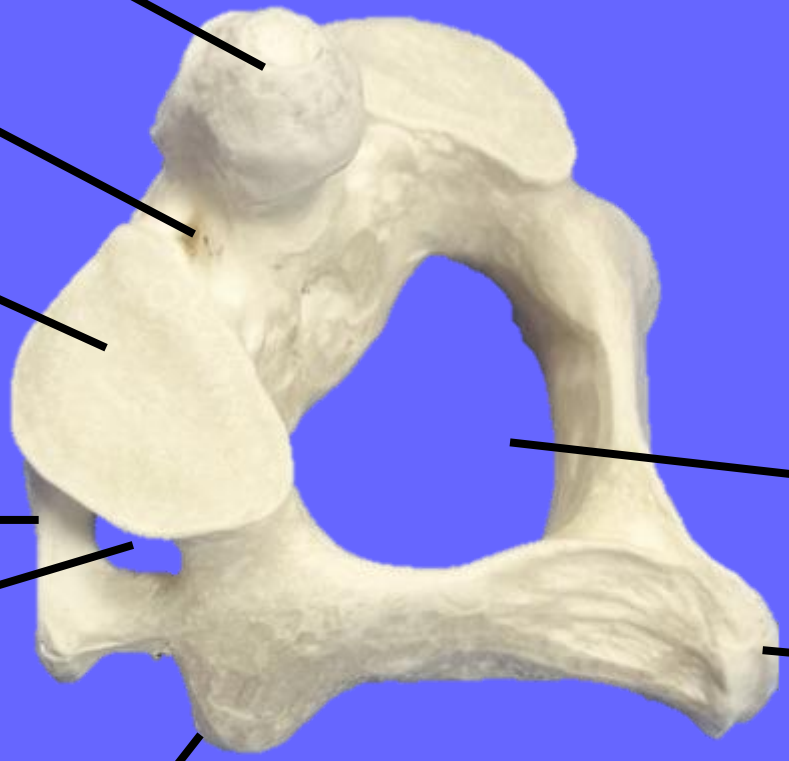
C1 superior view



C 2


Dens
Pedicle
Posterior articular facet
(for transverse ligament of atlas)
Superior articular facet
for atlas
Inferior articular process
Spinous process

C 2



Dens

Pedicle

Superior articular facet for atlas

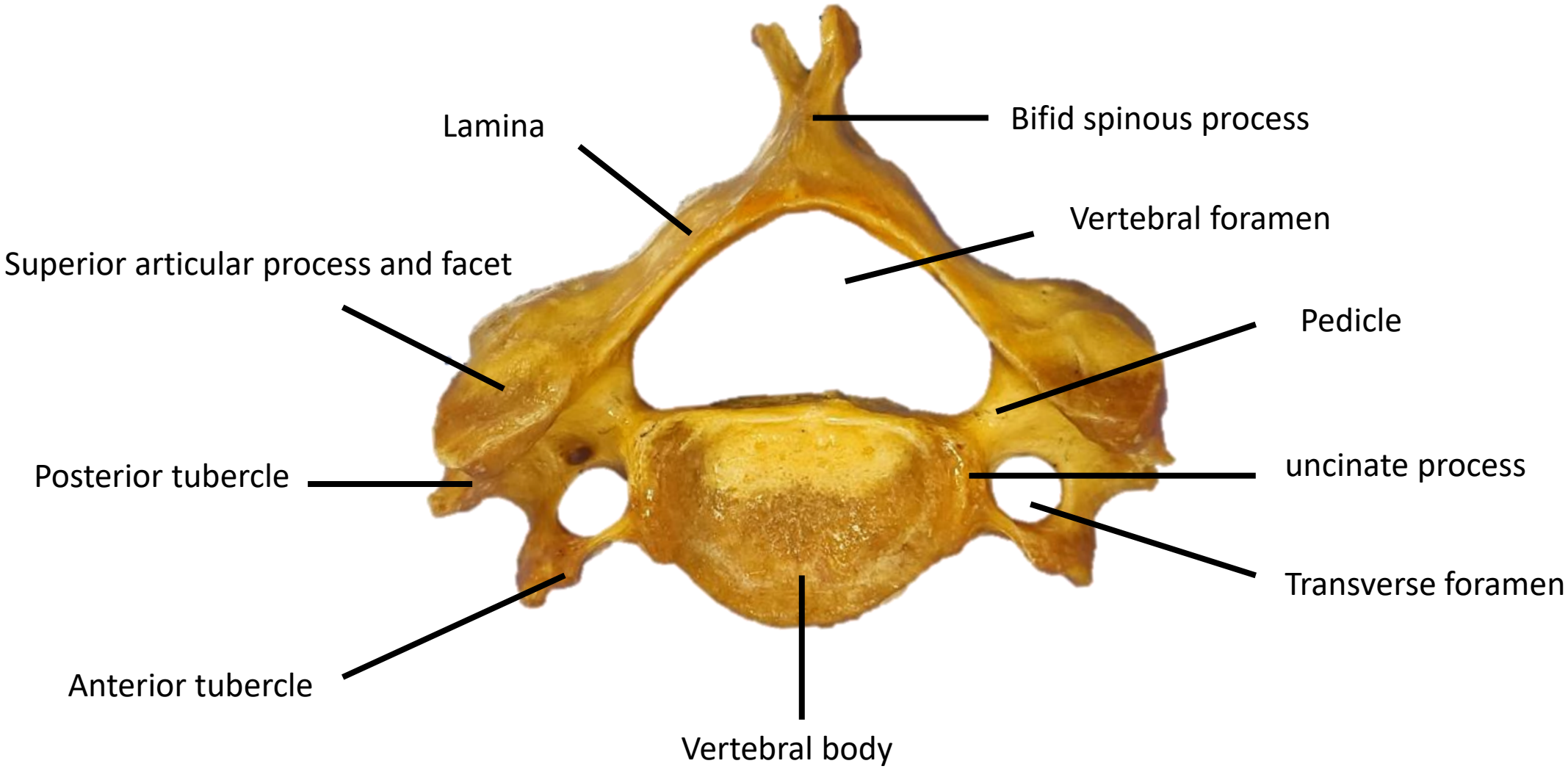
Transverse process

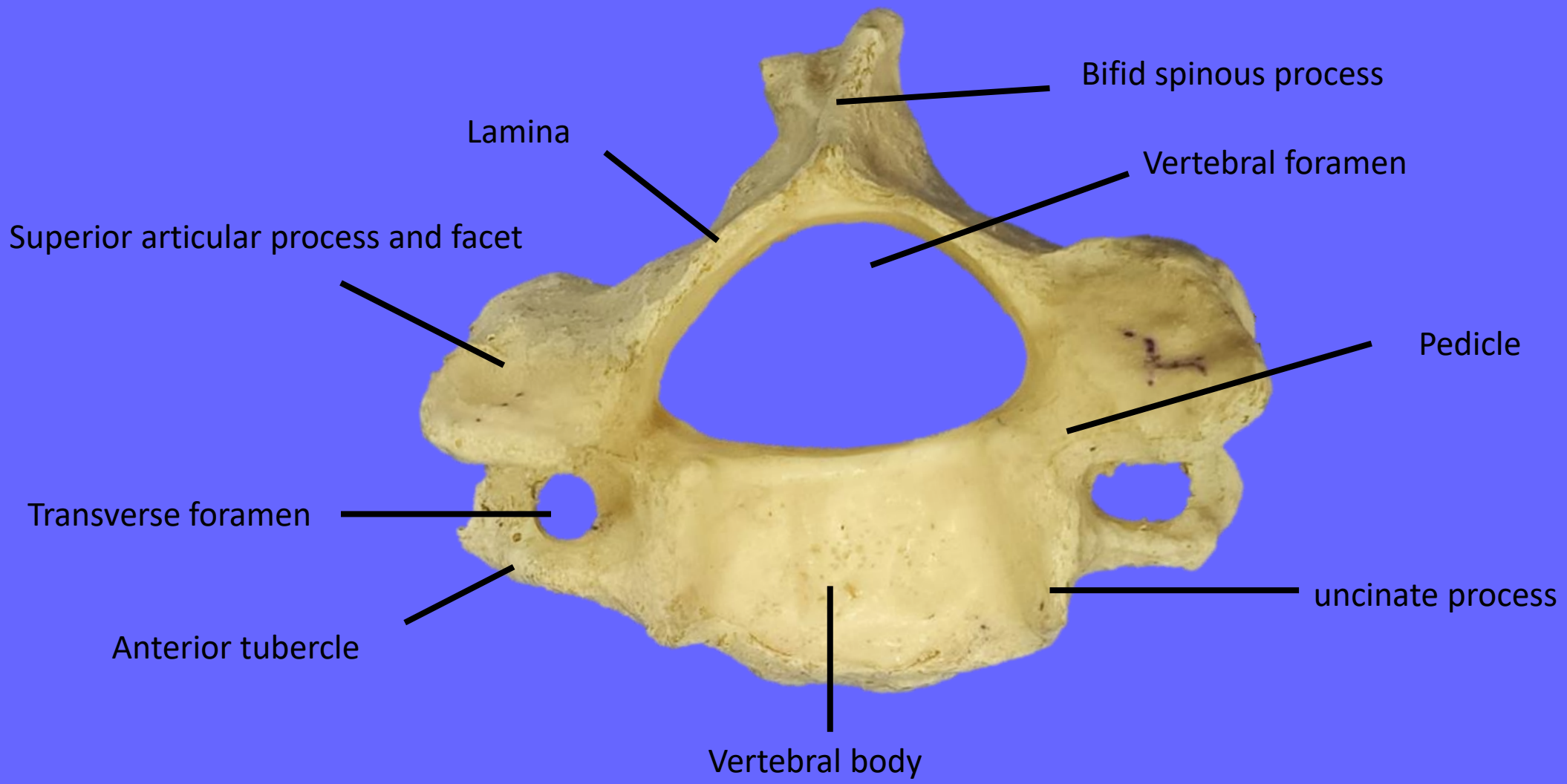
Transverse foramen

Inferior articular process

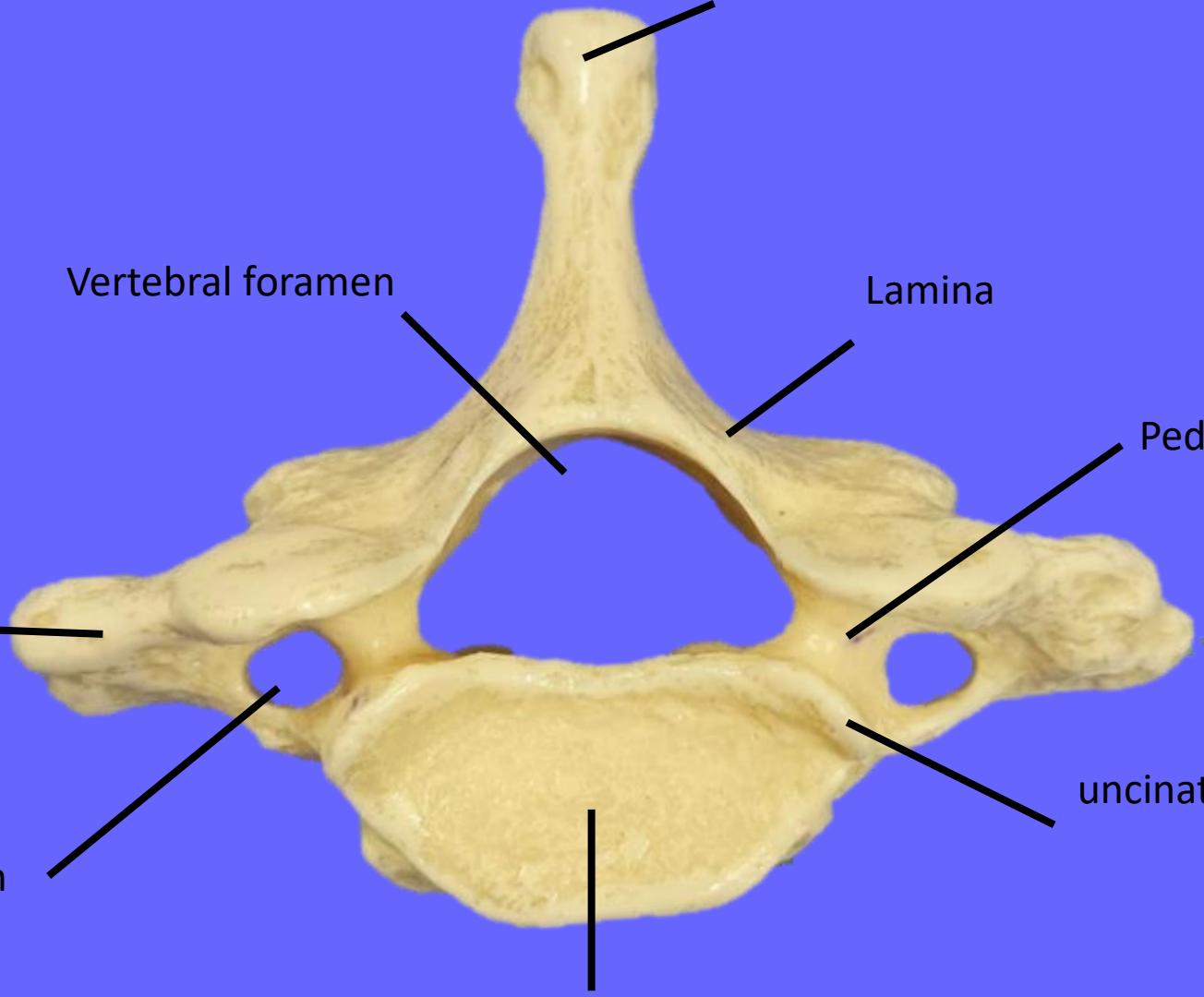
Vertebral foramen

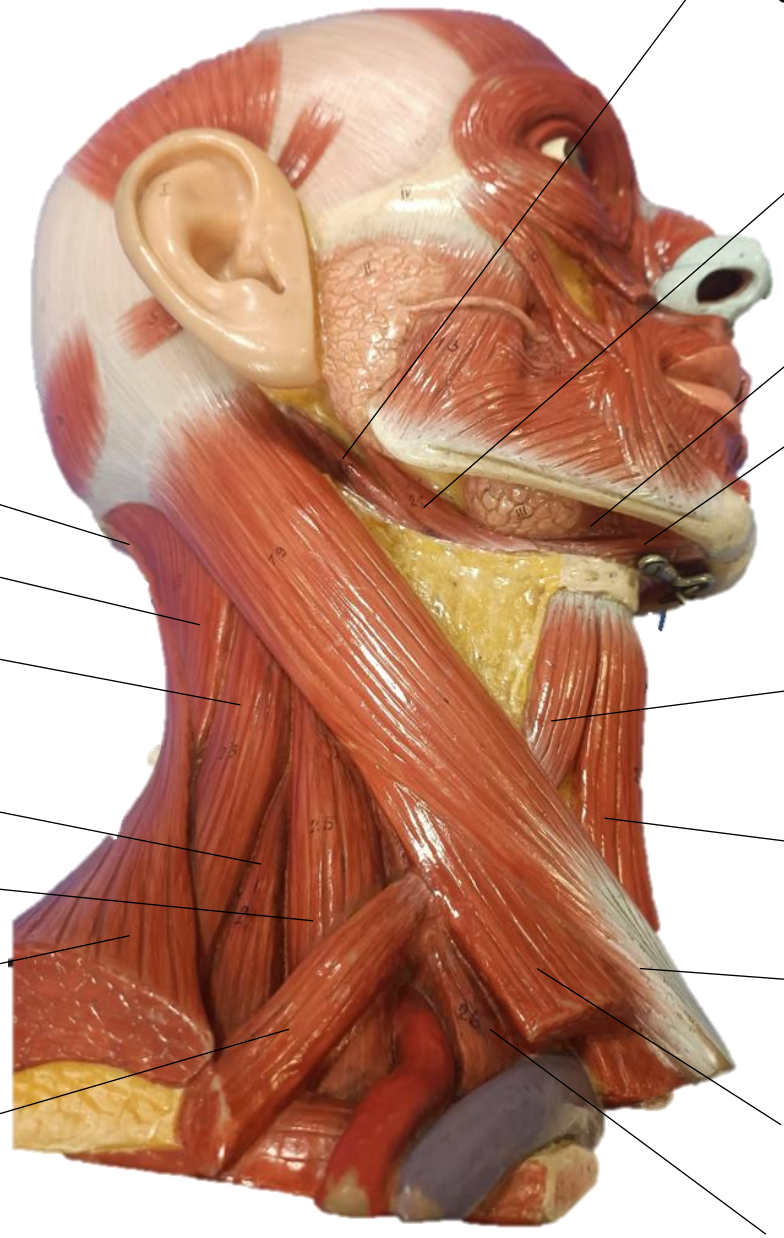
Spinous process


Lamina
Bifid spinous process
Vertebral foramen
Superior articular process and facet
Pedicle
Posterior tubercle
uncinate process
Transverse foramen
Anterior tubercle
Vertebral body


Bifid spinous process
Lamina
Vertebral foramen
Superior articular process and facet
Pedicle
Transverse foramen
uncinate process
Anterior tubercle
Vertebral body

C7


Spinous process
Vertebral foramen
Lamina
Pedicle
transverse process)
uncinate process
Transverse foramen
Vertebral body



Digastric muscle (posterior belly)

Stylohyoid muscle

Mylohyoid muscle

Digastric muscle (anterior belly)

Semispinalis capitis muscle

Splenius capitis muscle

Levator scapulae muscle

Omohyoid muscle (superior belly)

Posterior scalene muscle

Middle scalene muscle

Sternohyoid muscle

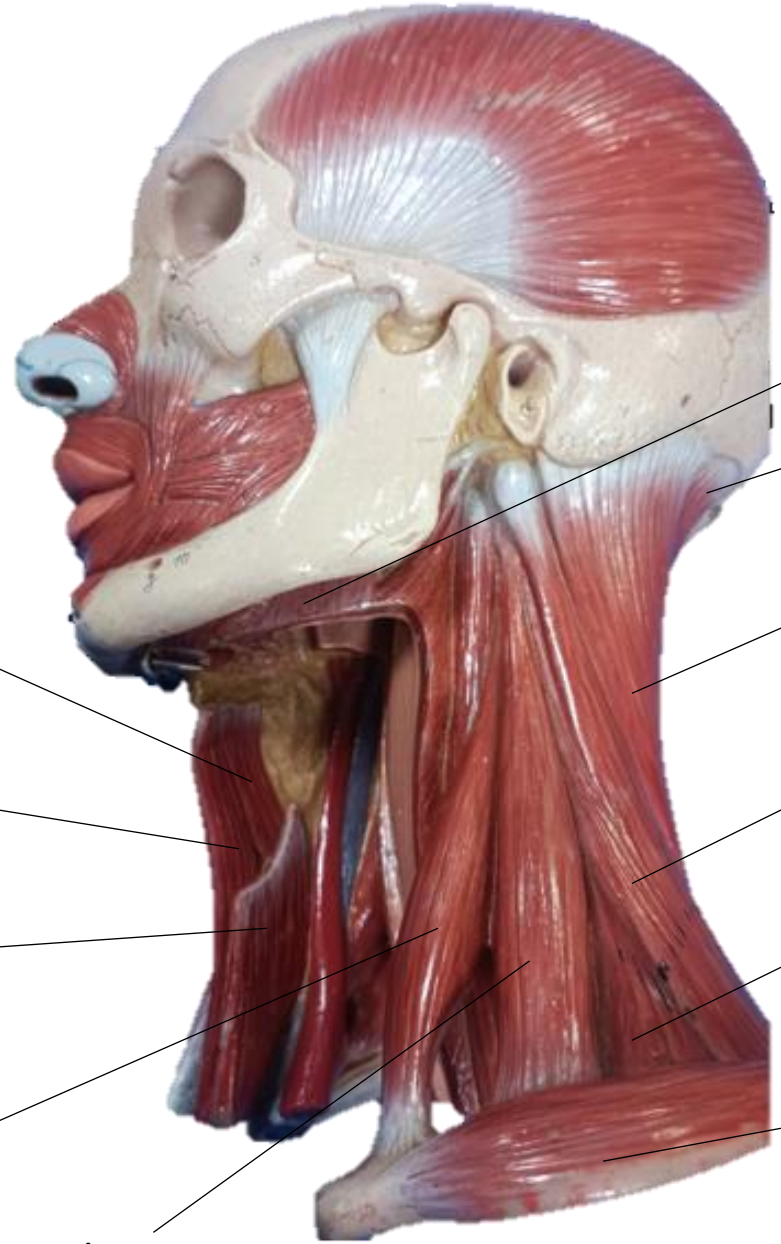
Trapezius muscle

Sternal head of sternocleidomastoid m.

Clavicular head of sternocleidomastoid m.

Omohyoid muscle (inferior belly)

Anterior scalene muscle



Hyoglossus muscle

Semispinalis capitis muscle

Splenius capitis muscle

Omohyoid muscle (superior belly)

Levator scapulae muscle

Sternohyoid muscle

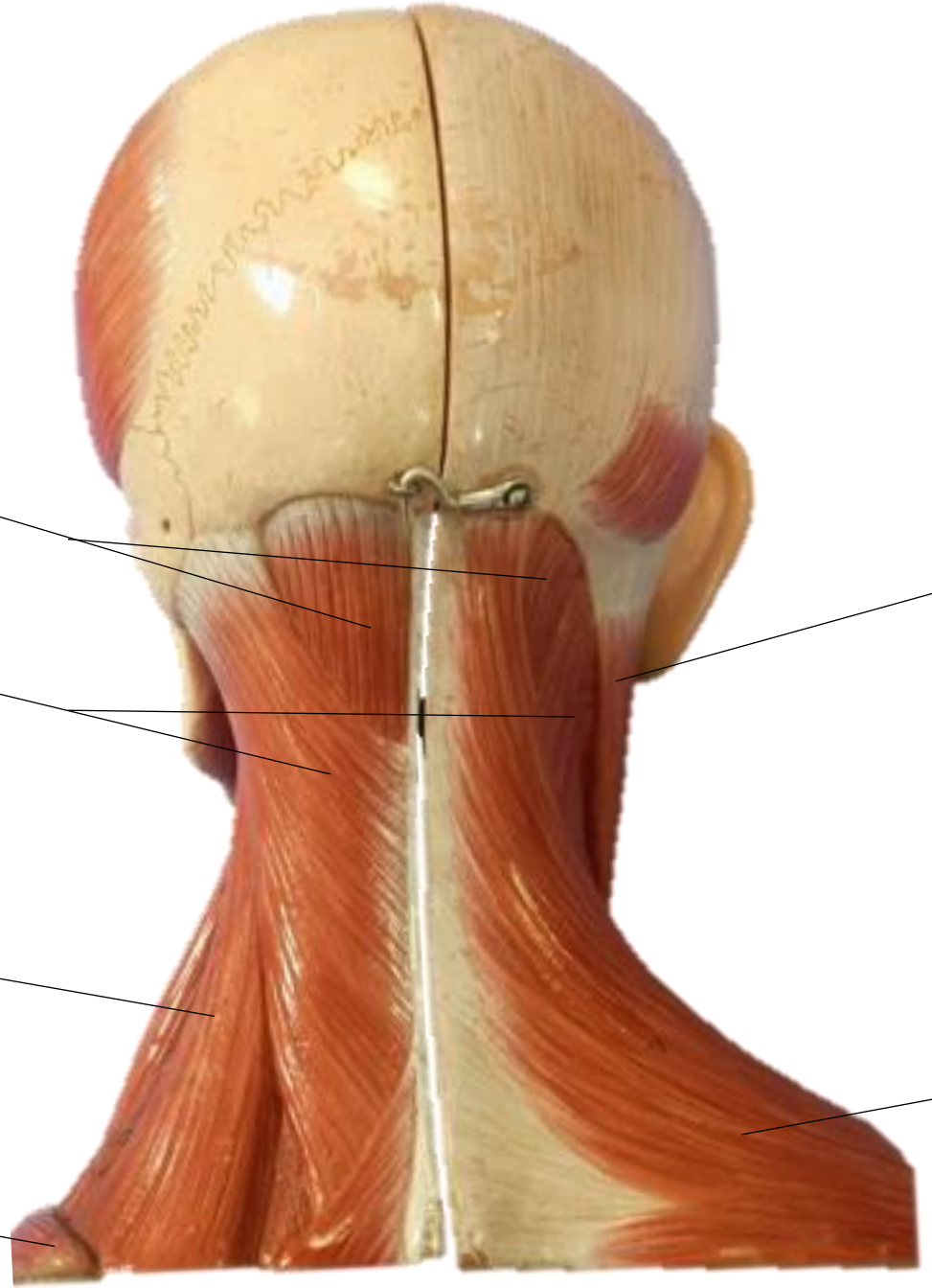
Posterior scalene muscle

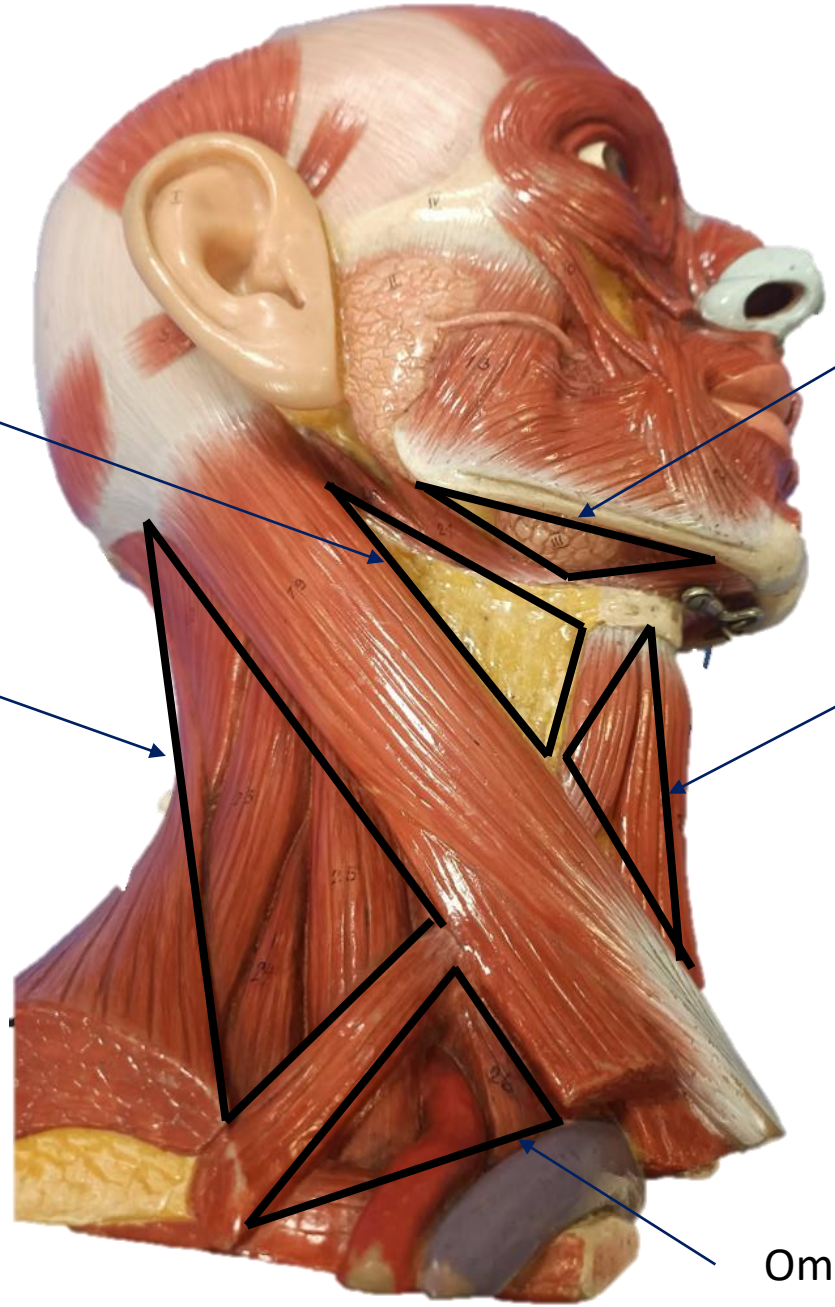
Sternothyroid muscle

Serratus anterior muscle

Anterior scalene muscle

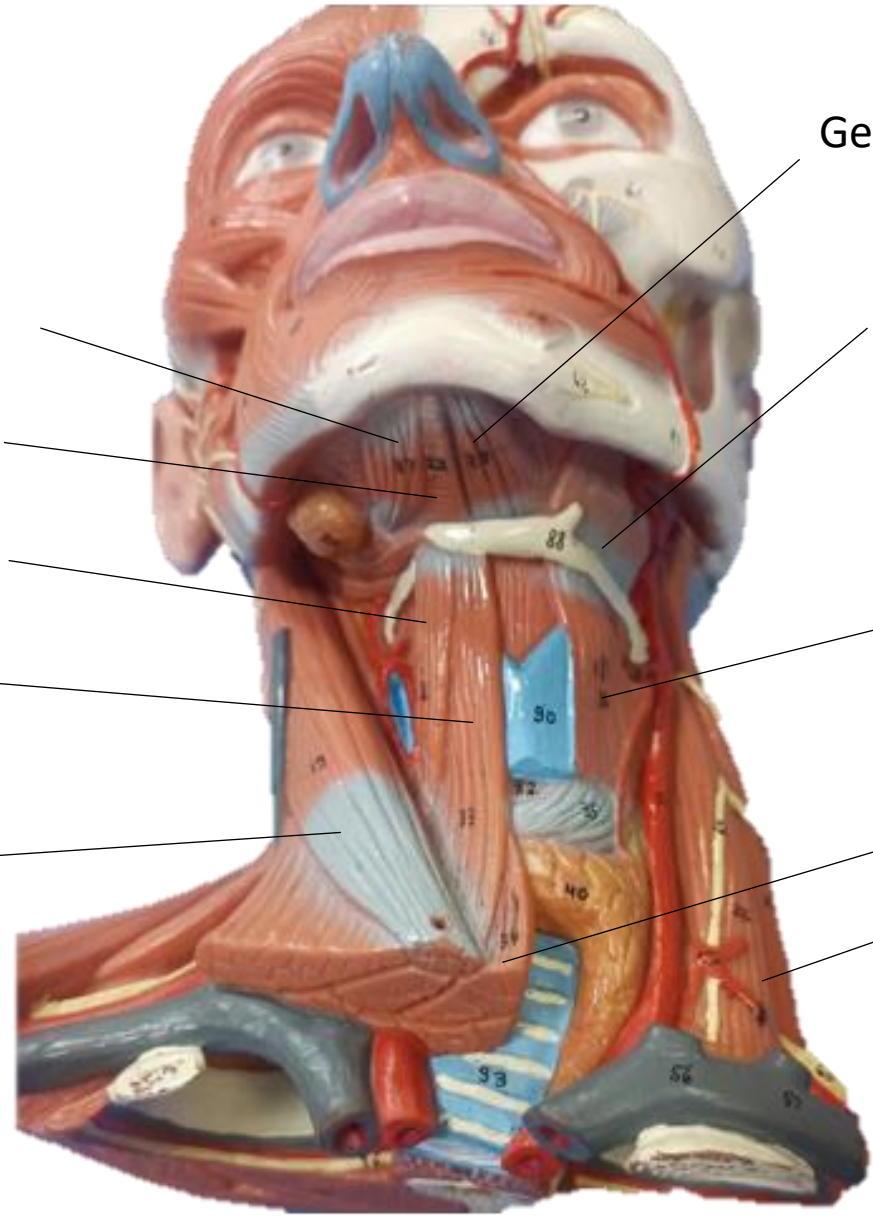
Middle scalene muscle

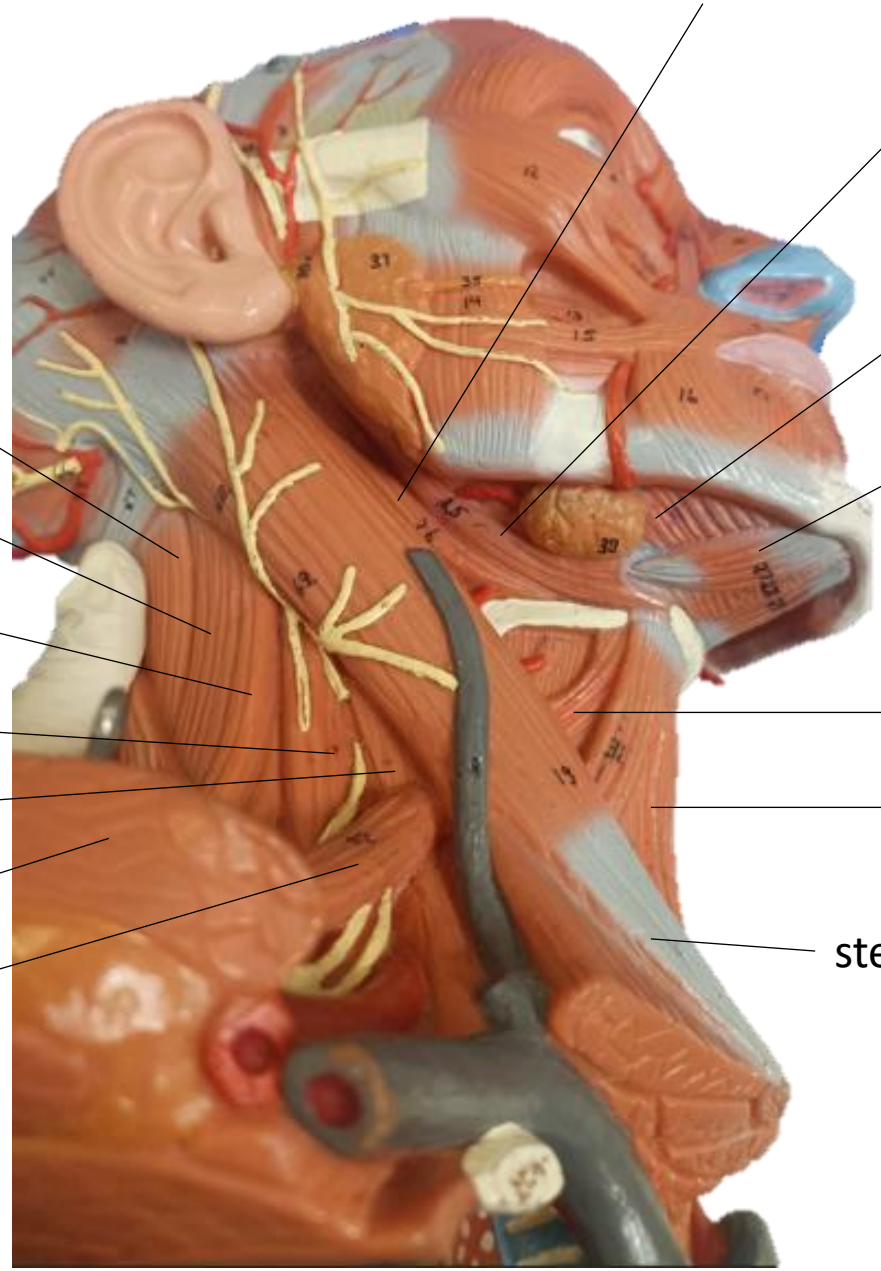

Semispinalis capitis muscle
Splenius capitis muscle
Levator scapulae muscle
Serratus anterior muscle
Sternocleidomastoid muscle
Trapezius muscle


Submandibular (digastric) triangle
Carotid triangle
Occipital triangle
Muscular triangle
Omoclavicular (subclavian) triangle

Muscular triangle




Geniohyoid
Digastric muscle (anterior belly)
Hyoglossus muscle
Mylohyoid muscle
Omohyoid muscle (superior belly)
Thyrohyoid muscle
Sternohyoid muscle
Sternothyroid muscle
sternocleidomastoid muscle
Anterior scalene muscle



Digastric muscle (posterior belly)

Stylohyoid muscle

Mylohyoid muscle

Digastric muscle (anterior belly)

Splenius capitis muscle

Levator scapulae muscle

Posterior scalene muscle

Middle scalene muscle

Anterior scalene muscle

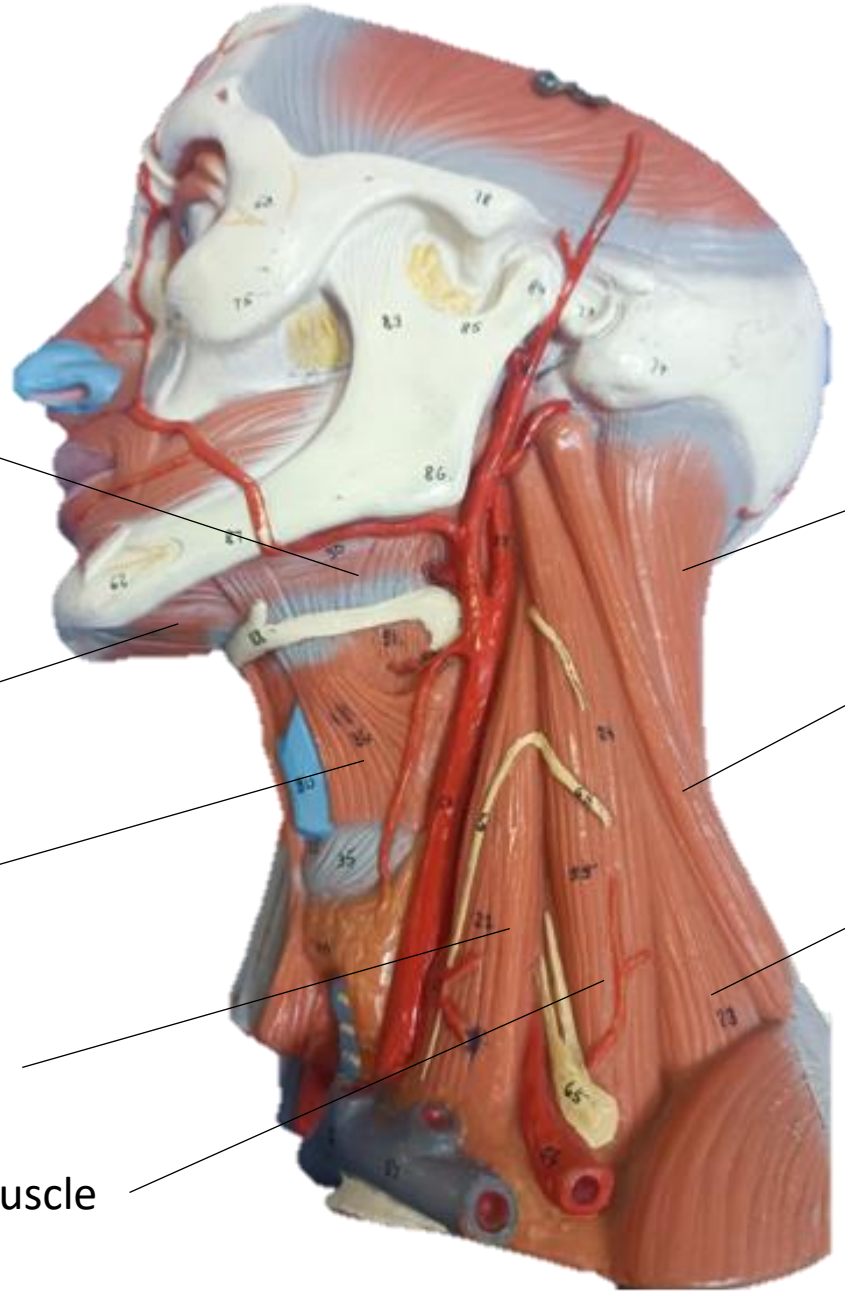
Trapezius muscle

Omohyoid muscle (inferior belly)

Omohyoid muscle (superior belly)

Sternohyoid muscle

sternocleidomastoid muscle



Hyoglossus muscle

Digastric muscle (anterior belly)

Thyrohyoid muscle

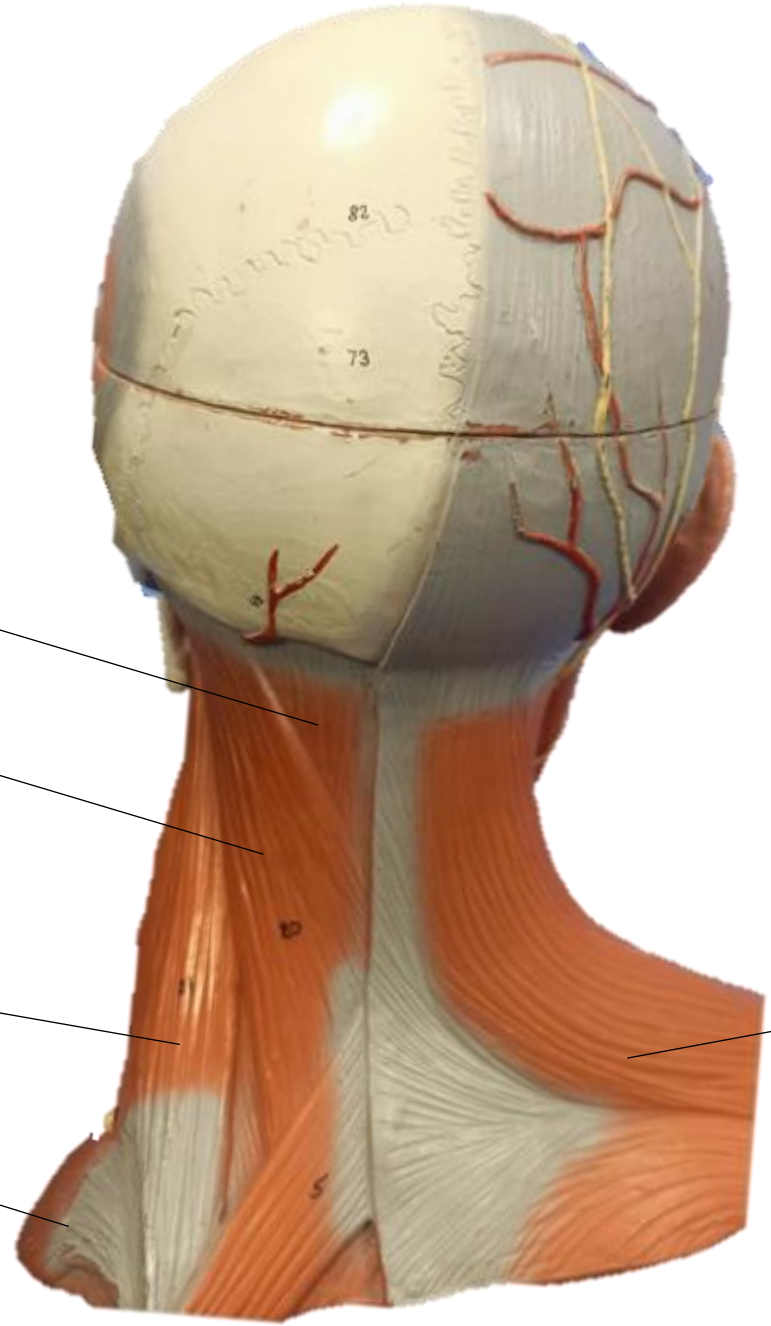
Anterior scalene muscle

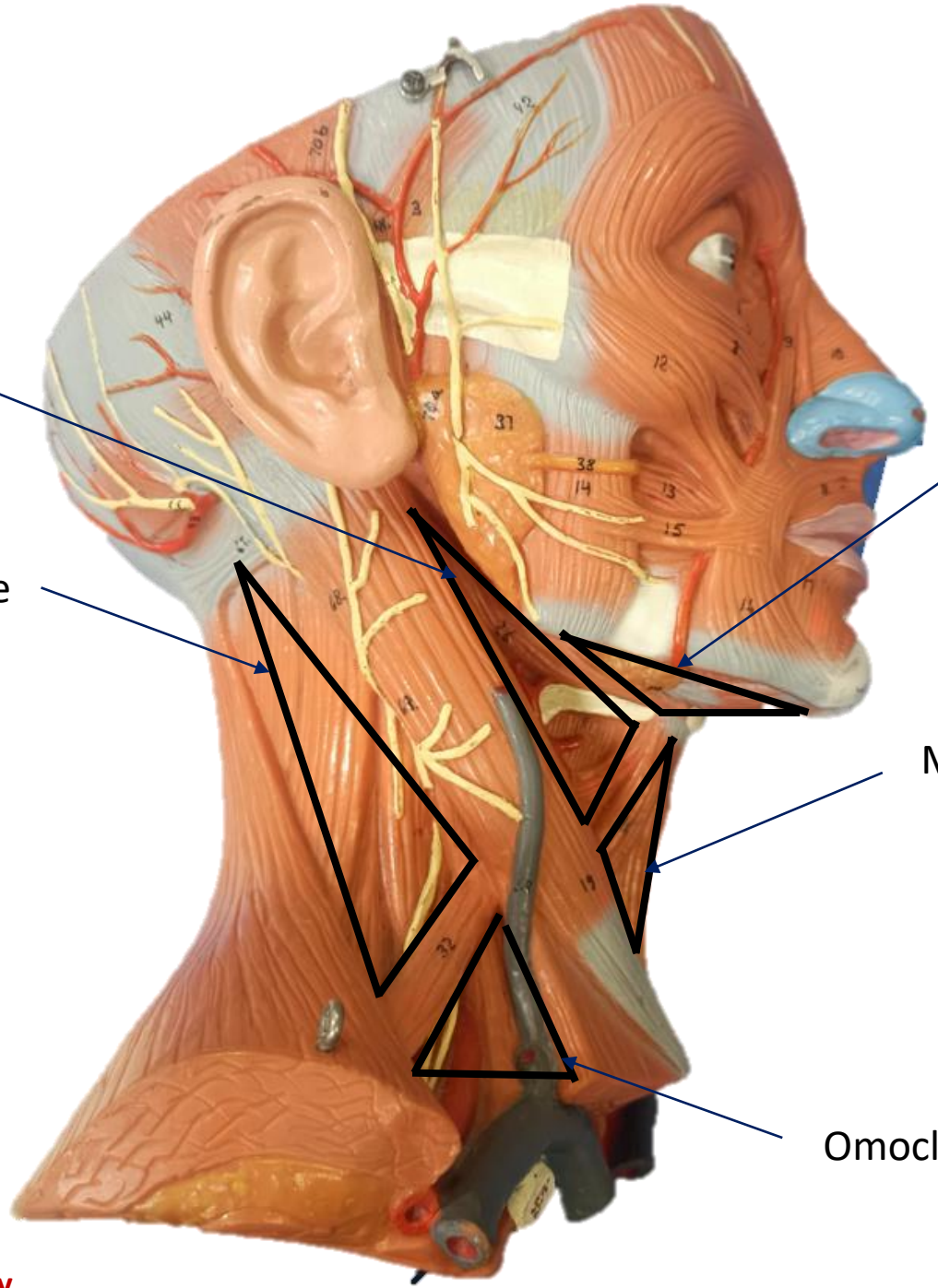
Middle scalene muscle

Splenius capitis muscle

Levator scapulae muscle

Posterior scalene muscle

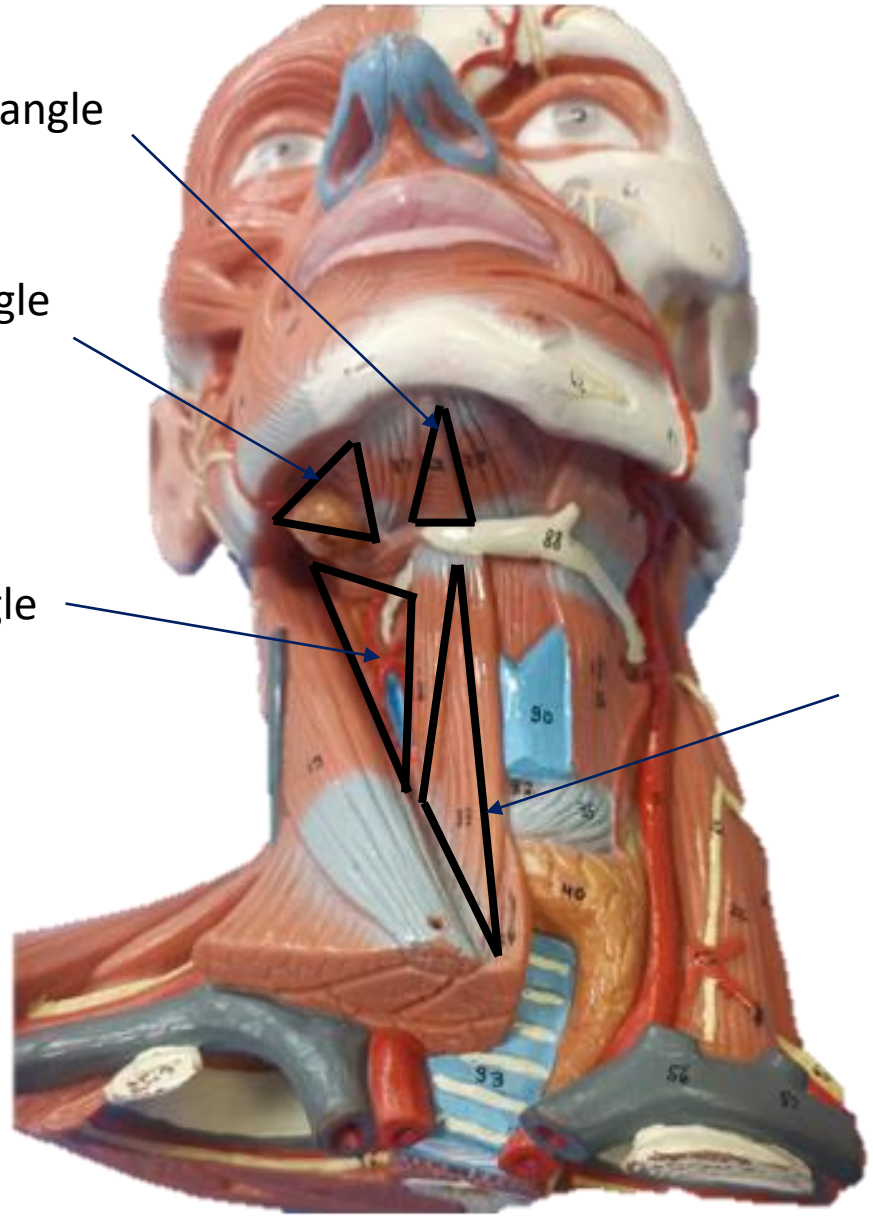

Semispinalis capitis muscle
Splenius capitis muscle
Levator scapulae muscle
Serratus anterior muscle
Trapezius muscle


Carotid triangle
Occipital triangle
Submandibular (digastric) triangle
Muscular triangle
Omoclavicular (subclavian) triangle

Submental triangle

Submandibular (digastric) triangle

Carotid triangle



Muscular triangle